

#### WHY DO THE COURSE?

- With our Guided Online MRI SHOULDER Mini Fellowship learn to become More Confident in assessing Shoulder MRIs, Making an Accurate Diagnosis and issuing reports Respected by Clinicians.
- Structured, guided learning for you to become more confident in assessing and reporting Shoulder MRI by focusing on how you would assess scans at work by learning Where to Look, What to Look for and How to Best Report it.
  - SEE HOW & WHAT YOU WILL LEARN Click Image below



#### WHO'S TEACHING

Dr Ravi Padmanabhan is the Director of Radiology
Education Asia. Originally from Australia and now based
in Singapore, he works in MSK and Spine MRI, CT and
Ultrasound Imaging and Intervention. He teaches by
simplifying complex topics into what's essential, with
the focus on what matters... Making daily reporting
Easier, Accurate and More Confident.

- Importantly, the course is **Guided** and you are not left on your own. Ask questions, clear doubts like an actual fellowship. (Click on image below to see more on how and what you will learn.)
- Through this Shoulder MRI Mini Fellowship we aim to make you More Confident to Assess, Diagnose and issue Reports Respected by Clinicians.

#### WHAT YOUR COLLEAGUES SAY

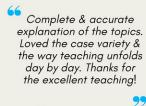

Excellent course.
It gives a practical
approach to report
cases. It's my reference
now in my daily work and
I am planning to join the
other courses.





Thanks very much!
Your approach has been
very helpful, & I feel like I've

Easy explanation of complex topics, well annotated images, superb video explanations. Easy to follow & comprehend. Magnificent course, totally worth it.

definitely improved in my assessment of the labrum & associated abnormalities.





### Dr KATIE 9

#### CPD/CME

30 CPD Hours for web-based learning by the Royal Australian and New Zealand College of Radiologists (RANZCR). RANZCR CPD/CME are recognized by most international licensing agencies.

# WHAT YOU WILL LEARN IN 30 DAYS TO MAKE YOUR DAILY REPORTING EASIER, MORE ACCURATE AND CONFIDENT

In all topics we cover the normal appearance, anatomy, relevant macroscopic pathology and learn Where to look, What to look for and How to report it with the aim of Making daily reporting Easier, Accurate and More Confident.



### 1.SEQUENCES/ REPORTING STRUCTURE/ HOW TO ASSESS

- The best sequences to use
- A pattern to assess the scan and
- A structure for reporting so that nothing is missed

#### 2. WHAT TO KNOW BEFORE FINDING LABRAL TEARS

- What's normal and how to describe the labral location
- The Middle Gleno Humeral Ligament: You need to know this to assess for variants
- Variants: What are they and how to differentiate from tears
  - Sublabral Recess
  - Sublabral Foramen
  - Buford Complex

### 3. SHOULDER INSTABILITY: A STRUCTURED WAY TO ASSESS AND REPORT

- Learn to assess for all the findings in a dislocation
  - Hill Sachs
  - Labral tears
  - Periosteal stripping
  - IGHL tear
  - Cartilage tear
  - Bony Bankart

#### 5. HAGL & HAGL

 What are they, what do they look like and how to find and report them.

#### 6. SLAP TEARS: CONFUSING, MAKE IT SIMPLER

 There are many types of SLAP tears. Learn the most common, their important findings and how to differentiate them from normal variants.

#### 7. DENERVATION: WHERE & WHAT TO LOOK FOR

- Suprascapular nerve
  - Denervation from paralabral cysts
  - Denervation from Parsonage turner
- Axillary Nerve denervation

### 8. CAPSULITIS & SYNOVITIS: VERY COMMON. LEARN HOW NOT TO MISS IT

- One of the most common abnormalities but easy to miss if you don't know where to look
  - IGHL capsulitis
  - Rotator interval capsulitis
  - A simpler way to find the Rotator Interval Structures
- The various appearance of joint synovitis and how to differentiate from a bland effusion.

#### 9. JOINT DEGENERATION

Cartilage, Bone and Labral changes with degeneration

#### 10. ACROMIO CLAVICULAR JOINT

- AC Joint Synovitis and Degeneration
- Subacromial space How and What to assess
- Os Acromiale: How to find it and How to assess for stability

#### 11. BURSA: THE THREE MAIN BURSA

- Subacromial Bursa
- Subcoracoid Bursa
- Subscapularis Bursa

#### 12. SUPRASPINATUS & INFRASPINATUS

 Start with the anatomy and how to differentiate the two tendons. Then learn how to find and differentiate ...

#### 13. TENDON DEGENERATION: ALL THE TYPES

- Fraying
- Tendonosis
- Delamination

#### 14. TENDON TEARS: LEARN ALL THE TYPES

- Delaminating tears
- Partial tears
  - Articular
  - Bursal
- · Localized full thickness tears
- · Complete full thickness tears
- What else to find and report
  - Tendon retraction
  - Atrophy
  - Fatty Infiltration

#### 15. SUBSCAPULARIS: AN EASIER WAY

- How best to localise the tendon insertion
- Learn to diagnose tendonosis and tears
- An easier way to find subscapularis tears.
- Assess the effect on the biceps tendon

## 16. BICEPS TENDON: EVERYTHING THAT GOES WRONG, IN AND OUTSIDE THE JOINT

- Intra and Extra articular Anatomy
- Learn to diagnose
  - Biceps tenosynovitis
  - Biceps Tendonosis and tears
  - Subluxation
  - The various types of Dislocation Rupture